

# Dawning of the new BLUE



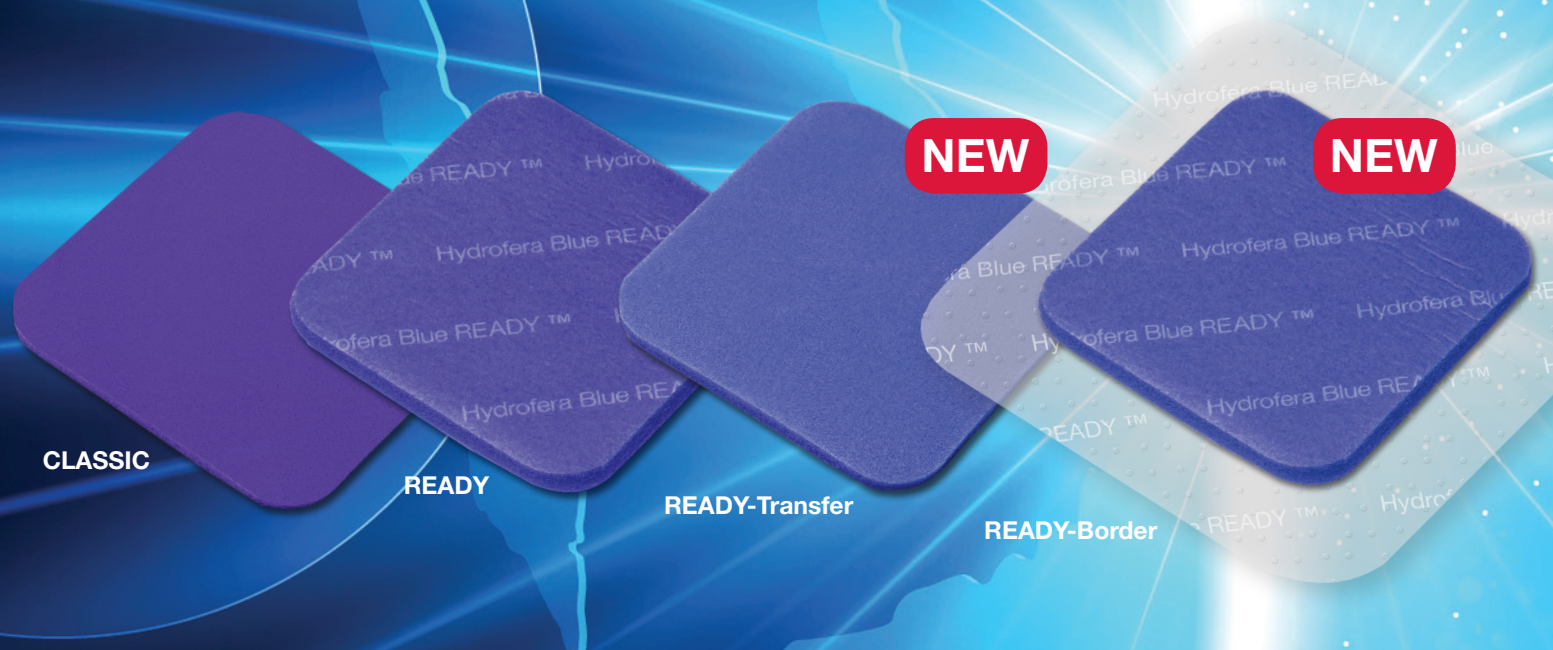

## The Newest Innovations to your Trusted Line of Hydrofera Blue Foam Dressings.

- Antibacterial
- Flatten Rolled Wound Edges\* 1-4
- Disrupt Biofilm\* 5-11
- Non-Cytotoxic
- Natural Negative Pressure\*
- Natural Autolytic Debridement\*

For more information call 1-860-337-7730 or visit [www.hydrofera.com](http://www.hydrofera.com)

REFERENCES: 1. Edwards K. New twist on an old favorite: gentian violet and methylene blue antibacterial foam dressings. *Adv Wound Care* (New Rochelle). 2016; Jan 1;5(1):11-18. 2. Swan H, Trovella VJ. Case study review: use of an absorbent bacteriostatic dressing for multiple indications. Poster presented at Clinical Symposium on Advances in Skin and Wound Care; September 9-11, 2011; Washington, DC. 3. Weir D, Blakely M. Case review of the clinical use of an antimicrobial PVA foam dressing. Poster presented at Symposium on Advances in Skin and Wound Care; April 18-21, 2012; Atlanta, GA. 4. Cornwell P, Mikulski L, Tramotozzi M. A comparison of two antimicrobial PVA foam dressings: a randomized prospective trial comparing PVA foam with two organic pigments to a silver based wound dressing. Poster presented at Symposium on Advanced Wound Care, May 2-5, 2004; Lake Buena Vista, Fla. 5. Malone M, Bjarnsholt T, McBain AJ, et al. The prevalence of biofilms in chronic wounds – a systematic review and meta-analysis of published data. *J Wound Care*. 2017; Jan 2;26(1):20-25. 6. Percival SL, Suleman L. Slough and biofilm: removal of barriers to wound healing by desloughing. *J Wound Care*. 2015; Nov;24(11):498-510. 7. Nakagami G, Schultz G, Gibson DJ, et al. Biofilm detection by wound blotting can predict slough development in pressure ulcers: a prospective observational study. *Wound Rep and Reg*. 2017; 25:131-138. 8. Applewhite AJ, Attar P, Liden B, Stevenson Q. Gentian violet and methylene blue polyvinyl alcohol foam antibacterial dressing as a viable form of autolytic debridement in the wound bed. *Surg Technol Int*. 2015 May; 26:65-70. 9. Hill R. Optimizing the wound bed by removing devitalized tissue and using methylene blue and gentian violet antibacterial foam dressings: a case series. Poster presented at Wounds Canada; May 12-14, 2017; Kamloops, BC. 10. Prest D. Managing challenging chronic wounds in the community setting using an antibacterial PVA foam dressing containing methylene blue and gentian violet. Poster presented at CAWC; October 29 – November 1, 2015; Toronto, ON. 11. Woo KY, Heil J. A prospective evaluation of methylene blue and gentian violet dressing for management of chronic wounds with local infection. *Int Wound J*. 2017; doi: 10.1111/iwj.12753 \* Classic Dressings

Hydrofera**BLUE**  
■■■■

Hydrofera Dressings manufactured by Hydrofera, LLC, 340 Progress Drive, Manchester, CT 06042, USA. Hydrofera Blue and the Hydrofera Blue logo are trademarks of Hydrofera, LLC. ©2019 [www.hydrofera.com](http://www.hydrofera.com)

*Hydrofera*<sup>®</sup>  
031-0919